## Amelioration of aluminium-induced liver damage by vitamin E

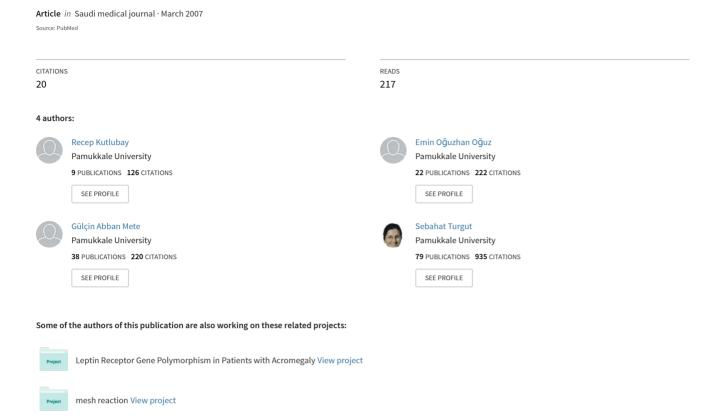

# Amelioration of aluminium-induced liver damage by vitamin E

Recep Kutlubay, MSc, PhD, Emin O. Oguz, MD, PhD, Gulcin Abban, MSc, PhD, Sebahat Turgut, DVM, PhD.

### **ABSTRACT**

**Objective:** To investigate the effects of aluminium sulphate on the microscopic morphology of the liver and on vitamin E amelioration of aluminium-induced liver damage.

Methods: Rats were injected intraperitoneally with aluminium sulphate alone or aluminium sulphate together with vitamin E, with saline injected rats used as the control group. The study took place in Pamukkale University Faculty of Medicine in 2005.

Results: The rats exposed to aluminium showed morphological changes in addition to previously reported biochemical changes in the liver. The antioxidant vitamin E significantly diminished the liver damage seen due to aluminium.

**Conclusion:** There is an apparent protective effect of vitamin E on parenteral aluminium exposure.

Saudi Med J 2007; Vol. 28 (2): 197-200

From the Department of Histology and Embryology (Kutlubay, Oguz, Abban) and the Department of Physiology (Turgut), Faculty of Medicine, Pamukkale University, Kinikli, Denizli, Turkey.

Received 18th July 2006. Accepted 24th October 2006.

Address correspondence and reprint request to: Dr. Emin O. Oguz, Pamukkale Universitesi, Tip Fakultesi, Dekanlik Binasi, Histoloji - Embriyoloji ABD, Kampus, 20070 Kinikli, Denizli, Turkey. Tel. +90 (538) 5999424. Fax. +90 (258) 2132874. E-mail: oguzemin@yahoo.com

Aluminium, the third most abundant element of the Earth's crust, is a non-essential and toxic metal in humans. <sup>1-4</sup> Aluminium and its salts are commonly used in daily life, a widespread use that was enhanced by the belief that it is non-toxic and is quickly excreted from the body in the urine. However, this element has a negative impact on human health. <sup>5</sup> Due to its abundance, every organism contains small quantities of aluminium, <sup>4,6,7</sup>

and it can be found in practically all of the tissues of mammals, including the brain, liver, kidney, heart, blood, and bones. 1-3,8 Aluminium accumulation in the liver leads to cholestasis.<sup>5</sup> There has been considerable debate as to whether chronic exposure to aluminium is involved in neuro-degenerative disorders, such as Alzheimer's disease, 9-12 dialysis, Parkinson's dementia, 13,14 and hepatotoxicity. 15,16 The toxic effects of aluminium appear to be mediated, at least in part, by free-radical generation.<sup>17,18</sup> The treatment commonly used in aluminium disorders is desferrioxamine. 19 However, desferrioxamine therapy is associated with undesirable side effects, it is very expensive, and it is only efficient when applied intravenously or subcutaneously.<sup>20</sup> The goal of this study was to investigate the effects of aluminium exposure on liver tissue. The potential protective effects of the anti-oxidant vitamin E on these aluminium effects on the liver were also analyzed.

**Methods.** Adult male albino Wistar rats weighing 180-200 g were housed in the Experimental Research Unit of the University of Pamukkale, Denizli, Turkey in 2005. They were reared under the supervision of a veterinarian, kept in a well-ventilated, noiseless environment, and allowed free access to food and water. The male animals were selected at random and divided into 4 groups; each group included 7 rats. The first, control group of rats was injected with saline (2) ml/200 g body weight), and the second group was injected with aluminium sulphate (one mg/200 g body weight) dissolved in saline. The third group of rats were injected with both aluminium sulphate (one mg/200 g body weight) dissolved in saline and vitamin E (100 mg/200 g body weight), while the fourth group of rats were injected with vitamin E only (100 mg/200 g body weight). The injections were performed intraperitoneally for a period of 2 weeks (3 times per week, namely, on Mondays, Wednesdays and Fridays), and at the end of the second week, they were sacrificed under anesthesia. The liver tissues of each rat were collected and processed for routine histology; they were sectioned, stained with hematoxylin and eosin, and analyzed and photographed

under light microscopy. The study was approved by the Pamukkale University Ethical Committee for Experimental Animals.

**Results.** In contrast to the liver samples from the control group (Figure 1), dilatation and bleeding areas were seen in the liver sinusoids in the rats in the aluminium group (group 2). There were spaces between the hepatocytes and some impairment in the radial arrangement around them. Significant cytoplasmic loss was seen with most of the group 2 hepatocytes; some of these also showed cell membrane defects and spacing around their nuclei. Some also showed nuclei that were greatly enlarged and with some indentations, while in others, the nuclei were small and ellipsoid in shape (Figure 2). In the group 3 rats, which had been co-exposed to aluminium and vitamin E, the liver tissues appeared almost normal. There was no sinusoidal dilatation or bleeding foci. Although there were some relatively small cytoplasmic spacing around the nuclei in some of these group 3 hepatocytes, they appeared to be much less damaged than those of the group 2 rats (Figure 3). The liver tissues in the rats given only vitamin E (group 4) had the same appearance as those of the control group (compare Figure 4 and Figure 1).

**Discussion.** Previous studies on aluminium toxicity have been based on biochemical analysis. 19,21-26 Thus, it has been seen that aluminium accumulation within the liver is associated with a number of biochemical changes, which include the release of enzyme markers of liver injury, and alterations in the oxidant status. 17,26 Our light microscopy findings following aluminium exposure of rat liver tissue show structural changes in the sinusoids that are accompanied by hepatocyte column and cytoplasmic, nuclear, and cell membrane alterations in these hepatocytes, all of which support the previously reported biochemical alterations that have been reported to be due to aluminium damage to the liver. Our findings therefore add to our current

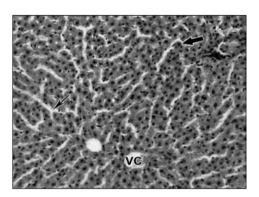

Figure 1 - Liver samples from group I rats (controls). Vena centralis (VC), sinusoid (thin arrow), hepatocyte (thick arrow). Stained with hematoxylin and eosin. Original magnification: 10x.

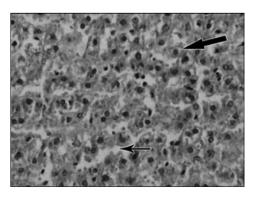

**Figure 2 -** Liver samples from group II rats (aluminium treated). Sinusoid (thin arrow), hepatocyte (thick arrow). Stained with hematoxylin and eosin. Original magnification: 40x.

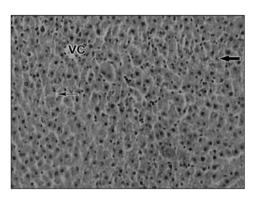

Figure 3 - Liver samples from group III rats (aluminium + vitamin E). Vena centralis (VC), sinusoid (thin arrow), hepatocyte (thick arrow). Stained with hematoxylin and eosin. Original magnification:

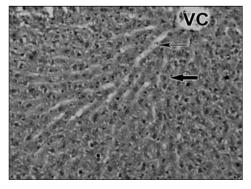

Figure 4 - Liver samples from group IV rats (vitamin E alone). Vena centralis (VC), sinusoid (thin arrow), hepatocyte (thick arrow). Stained with hematoxylin and eosin. Original magnification:

knowledge of liver pathology in terms of aluminium damage, and they are relevant to those cases where liver biopsies have been obtained from people who have been exposed to environmental or work-place aluminium for certain lengths of time.

The treatment commonly used in aluminium disorders is desferrioxamine, which is a chelator that has a large capacity to decrease the aluminium body burden by increasing its excretion in the urine.<sup>19</sup> However, as indicated above, it is only efficient when it is applied intravenously or subcutaneously and it has been shown that desferrioxamine therapy has side effects that are often not well tolerated.<sup>20</sup> Thus, its application limits the success of this therapy, while it has also been seen to be an expensive treatment.<sup>20</sup> Aluminium treatment has been associated with significantly reduced vitamin E concentrations in the plasma, which might be due to increased processing of this antioxidant due to the increased levels of oxidant stress.<sup>22</sup> Previous studies have also shown that as an antioxidant, vitamin E may improve the pro-oxidant effects of aluminium. Kenneth et al,<sup>27</sup> reported that antioxidants can protect mouse hepatocytes from aluminium toxicity, while Chinoy and Memon,<sup>28</sup> reported partial protection from aluminiuminduced hepatotoxicity in the rat with vitamins E and C. Perhaps more surprisingly, dietary vitamin E supplementation has been associated with a significant reduction in the plasma and hepatic concentrations of aluminium.22

In the present study, vitamin E was demonstrated to serve as an antioxidant, and to prevent the degenerative effects of aluminium on the microscopic morphology of rat liver tissue. The dilatations in the sinusoids were significantly reduced, and the hepatocyte columns maintained a normal structure in the aluminium plus vitamin E co-exposed group. In addition to this, the cytoplasmic spacing around the nuclei was no longer seen, and the hepatocyte nuclei had a normal appearance. The results of this study thus clearly demonstrate that vitamin E co-treatment under aluminium exposure ameliorates the histological alterations in the liver tissue that is caused by aluminium exposure by itself. On the other hand, the livers of the rats treated only with vitamin E were histologically comparable to those in the control group, suggesting that vitamin E itself has no observable side effects. In addition, vitamin E is much more cost efficient in comparison to desferrioxamine. Thus, this study indicates that vitamin E can be used clinically as a protective treatment against the adverse effects of aluminium. It will also be important to evaluate the effects of such aluminium exposure in liver tissue, and its amelioration by vitamin E, at the electron microscopy level in order to strengthen these findings.

In conclusion, our findings in the present study are in agreement with those of Abubakar et al.<sup>22</sup> Thus,

aluminium administration appears to increase the oxidant stress in the liver, and this is an effect that can be offset by concomitant dietary vitamin E, which could be acting via aluminium absorption or excretion.

**Acknowledgments.** We sincerely thank Dr. Chris Berrie for his extensive Scientific English Use corrections.

### References

- Domingo JL, Gómez M, Llobet MT, Corbella J. Parenteral citric acid for aluminium intoxication. *Lancet* 1988; 2: 1362-1363.
- Domingo JL, Gómez M, Llobet MT, Corbella J. Influence of some dietary constituents on aluminium absorption and retention in rats. *Kidney Int* 1991; 39: 598-601.
- Schetinger MRC, Boman CD, Morsch VM, Bohrer D, Valentim LM. Rodrigues SR. Effects of aluminum sulfate on delta-aminolevulinate dehydratase from kidney, brain, and liver of adult mice. *Bratz J Med Biol Res* 1999; 32: 761-766.
- Schetinger MRC, Morsch VM, Bohrer D. Aluminum: Interaction with nucleotides and nucleotidases and analytical aspects of 1st determination. *Struct Bond* 2002; 104: 99-137.
- Osinska E, Kanoniuk D, Kusiak A. Aluminium hemotoxicity mechanisms. *Ann Univ Mariae Curie Skłodowska [Med]* 2004; 59: 411-416.
- 6. Williams RJP. What is wrong with aluminium? The J.D. Birchall Memorial Lecture. *J Inorg Biochem* 1999; 76: 81-88.
- Yokel RA. Brain uptake, retention and efflux of aluminum and manganese. Coordination. Chem Rev 2002; 228: 97-113.
- Yokel RA, Meurer KA, Skinner TL, Fredenburg AM. The 3-hydroxypyridin-4-ones more effectively chelate aluminum in a rabbit model of aluminum intoxication than does desferrioxamine. *Drug Metab Dispos* 1996; 24: 105-111.
- Perl DP, Bondy AR. Alzheimer's disease: X-ray spectrometric evidence of aluminium accumulation in neurofibrillary tanglebearing neurons. Science 1980; 208: 297-299.
- Good PF, Perl DP, Bierer LM, Schmeidler J. Selective accumulation of aluminum and iron in the neurofibrillary tangles of Alzheimer's disease: a laser microprobe (LAMMA) study. *Ann Neurol* 1992; 31: 286-292.
- Bjertness E, Candy JM, Torvik A, Ince P, McArthur F, Taylor GA, et al. Content of brain aluminum is not elevated in Alzheimer disease. *Alzheimer Dis Assoc Disord* 1996; 10: 171-174
- Flaten TP. Aluminium as a risk factor in Alzheimer's disease, with emphasis on drinking water. *Brain Res Bull* 2001; 55: 187-196.
- 13. Hirsch EC, Brandel JP, Galle P, Javoyagid F, Agid Y. Iron and aluminum increase in the substantia nigra of patients with Parkinson's disease: an x-ray microanalysis. *J Neurochem* 1991; 56: 446-451.
- Erasmus RT, Kusnir J, Stevenson WC, Lobo P, Herman MM, Wills MR, et al. Hyperalbuminemia associated with liver transplantation and acute renal failure. *Clin Transplant* 1995; 9: 307-311.
- Yumoto S, Ohashi H, Nagai HS, Kakimi A, Ishikawa K, Kobayashi, et al. Aluminum toxicity in the rat liver and brain. *Nucl Instrum Methods Phys Res B* 1993; 75: 188-190.
- 16. Chinoy NJ, Patel TN. Reversible toxicity of fluoride and aluminium in liver and gastrocnemius muscle of female mice. *Fluoride* 1999; 32: 215-229.

- Moumen R, Ait-Oukhatar N, Bureau F, Fleury C, Bougle D, Arhan P, et al. Aluminium increases xanthine oxidase activity and disturbs antioxidant status in the rat. *J Trace Elem Med Biol* 2001; 15: 89-93.
- 18. Anane R, Creppy EE. Lipid peroxidation as a pathway to aluminium cytotoxicity in human skin fibroblast cultures: prevention by superoxide dismutase plus catalase and vitamins E and C. *Hum Exp Toxicol* 2001; 20: 477-481.
- Missel JR, Schetinger MR, Gioda CR, Bohrer DN, Packolski IL, Zanatta N, et al. Chelating effects of novel pyrimidines in a model of aluminum intoxication. *J Inorg Biochem* 2005; 99: 1853-1857.
- Nicholas JCB, Dawes PT, Davies JD, Freemon AJ. Persisting aluminium-related bone disease after cadaveric renal transplantation. *Nephrol Dial Transplant* 1999; 14: 202-204.
- Buchman AL, Neely M, Grossie VB, Truong L, Lykissa E, Ahn C. Organ heavy-metal accumulation during parenteral nutrition is associated with pathologic abnormalities in rats. *Nutrition* 2001: 17: 600-606.
- Abubakar MG, Taylor A, Ferns GA. Aluminium administration is associated with enhanced hepatic oxidant stress that may be offset by dietary vitamin E in the rat. *Int J Exp Pathol* 2003; 84: 49-45.

- 23. Neill D, Leake A, Hughes D, Keith AB, Taylor GA, Allsop D, et al. Effects of aluminium on expression and processing of amyloid precursor protein. *J Neurosci Res* 1996; 36: 395-403.
- 24. Quartley B, Esselmont G, Taylor A, Dobrota M. Effects of oral aluminum citrate on short-term tissue distribution of aluminum. *Food Chem Toxicol* 1993; 39: 543-548.
- Spencer AJ, Wood JA, Saunders HC, Freeman MS, Lote CJ. Aluminium deposition in liver and kidney following acute intravenous administration of aluminium chloride or citrate in conscious rats. *Hum Exp Toxicol* 1993; 14: 787-794.
- Wilhelm M, Jaeger DE, Schullcablitz H, Hafner D, Idel H. Hepatic clearance and retention of aluminium: studies in the isolated perfused rat liver. *Toxicol Lett* 1996; 89: 257-263.
- Abreo K, Sella M, Alvarez-Hernandez X, Jain S. Antioxidants prevent aluminum-induced toxicity in cultured hepatocytes. *J Inorg Biochem* 2004; 98: 1129-1134.
- Chinoy NJ, Memon MR. Beneficial effects of some vitamins and calcium on fluoride and aluminium toxicity on the gastrocnemius muscle and liver of male mice. *Fluoride* 2001; 34: 21-33.

### Related topics

Sutken E, Inal M, Ozdemir F. Effects of vitamin E and gemfibrozil on lipid profiles, lipid peroxidation and antioxidant status in the elderly and young hyperlipidemic subjects. *Saudi Med J* 2006; 27: 453-459.

Baran OP, Kervancioglu P, Akkus M, Nergiz Y. Ultrastructural investigation of the protective role of folic acid and vitamin E against toxic effects of valproic acid on maternal liver tissue during period of gestation. *Saudi Med J* 2006; 27: 407-409.

Al-Ayadhi LY, Korish AA, Al-Tuwaijri AS. The effect of vitamin E, L-arginine, N-nitro L-arginine methyl ester and forskolin on endocrine and metabolic changes of rats exposed to acute cold stress. *Saudi Med J* 2006; 27: 17-22.