

# *Examination of the Relationship Between Sella Turcica and Impacted Maxillary Canine Teeth: A Retrospective Study*

Gözde Açıkgöz<sup>1-a\*</sup>, İrfan Sarıca<sup>2-b</sup>, Nebiha Hilal Bilge<sup>3-c</sup>, Hayati Murat Akgül<sup>1-d</sup>

<sup>1</sup> Department of Oral and Maxillofacial Radiology, Faculty of Dentistry, Pamukkale University, Denizli, Turkiye.

<sup>2</sup> Health Cares Vocational School, Bezmialem Vakıf University, İstanbul, Turkiye.

<sup>3</sup> Dr. Dt., Erzurum, Turkiye.

\*Corresponding author ABSTRACT **Research Article** Objectives: In the present study, we aimed to compare the morphological shape and linear dimensions of the History sella turcica (ST) between individuals with and without impacted maxillary canines (IMC). Materials and Methods: Cone-beam computed tomography scans of 120 individuals with IMC (study group) Received: 09/10/2023 were obtained, retrospectively. This study group was divided into three subgroups: group I (n=40), right IMC; Accepted: 11/02/2024 group II (n=44), left IMC; and group III (n=36), bilateral IMC. A control group of 40 individuals without IMC were included in this study from the same archive. The study group was divided into three subgroups: group I (n=40), right IMC; group II (n=44), left IMC; and group III (n=36), bilateral IMC. The shape and the linear dimensions of the ST were evaluated in all groups. Data were analyzed using an independent sample t-test and the chi-square test. The significance level was assigned as p<0.05. Results: The linear dimensions -length, depth, and diameter- of the ST in the control group were significantly different from those in group I (p=0.050, p=0.001, and p=0.018, respectively), group II (p=0.040, p=0.048, and p=0.006, respectively), and group III (p=0.014, p=0.039, and p=0.007, respectively). In addition, there were no statistically significant associations among ST types in the control and study groups. Conclusions: The length, depth, and diameter of the ST were greater in the control group than in the individuals with unilateral or bilateral IMC. Also, no relationship was found between the morphological shapes of the ST in individuals with and without IMC. Keywords: Cone-Beam Computed Tomography, Impacted Canines, Sella Turcica.

# Gömülü Maksiller Kanin Dişleri ile Sella Tursika Arasındaki İlişkinin İncelenmesi: Retrospektif Bir Çalışma

	OZ						
Süreç	Amaç: Bu çalışmada, gömülü maksiller kanin dişleri (GMKD) gömülü olan ve olmayan bireyler arasında sella						
	tursikanın (ST) morfolojik şeklini ve doğrusal boyutlarını karşılaştırmayı amaçladık.						
Geliş: 09/10/2023	Gereç ve Yöntemler: GMKD olan 120 bireyin (çalışma grubu) konik ışınlı bilgisayarlı tomografi görüntüleri						
Kabul: 11/02/2024	retrospektif olarak elde edildi. Bu çalışma grubu üç alt gruba ayrıldı: grup I (n=40), sağ GMKD olan bireyler; grup						
	II (n=44), sol GMKD olan bireyler ve grup III (n=36), iki taraflı GMKD olan bireyler. Aynı arşivden GMKD olmayan						
	40 bireylik bir kontrol grubu çalışmaya dâhil edildi. ST'nin şekli ve doğrusal boyutları tüm gruplarda						
	değerlendirildi. Veriler bağımsız örneklem t testi ve ki-kare testi kullanılarak analiz edildi. Anlamlılık düzeyi						
	p<0,05 olarak belirlendi.						
	Bulgular: Kontrol grubundaki ST'nin doğrusal boyutları –uzunluk, derinlik ve çap– grup I (sırasıyla p=0,050,						
	p=0,001 ve p=0,018), grup II (sırasıyla p=0,040, p=0,048 ve p=0,006) ve grup III'tekilerden (sırasıyla p=0,014,						
	p=0,039 ve p=0,007) önemli ölçüde farklıydı. Ayrıca kontrol ve çalışma gruplarında ST tipleri arasında istatistiksel						
	olarak anlamlı bir ilişki bulunamamıştır.						
License	Sonuçlar: ST'nin uzunluğu, derinliği ve çapı, kontrol grubunda tek taraflı veya iki taraflı GMKD olan bireylere göre						
	daha büyüktü. Ayrıca GMKD olan ve olmayan bireylerde ST'nin morfolojik şekilleri arasında bir ilişki						
	bulunamamıştır.						
This work is licensed under							
Creative Commons Attribution 4.0	Anahtar Kelimeler: Konik Işınlı Bilgisayarlı Tomografi, Gömülü Kanin Dişler, Sella Tursika.						
International License							
a 🔄 gderindag@pau.edu.tr	D https://orcid.org/0000-0003-0147-1798 • 🛛 rfnsrc@gmail.com						
۰ 🧕 n.hilalbilge@gmail.com	b https://orcid.org/0000-0003-3651-6466 <sup>a</sup> 🙆 hakgul@pau.edu.tr b <u>https://orcid.org/0000-0002-0830-0054</u>						

How to Cite: Açıkgöz G, Sarıca I, Bilge NH, Akgül HM. (2024) Examination of the Relationship Between Sella Turcica and Impacted Maxillary Canine Teeth: A Retrospective Study, Cumhuriyet Dental Journal, 27(1):41-47.

## Introduction

The sella turcica (ST), where the pituitary gland is located, is an important anatomical structure of the middle cranial fossa.<sup>1,2</sup> This structure develops through a complex process with different origins. The anterior part of the ST predominantly develops from neural crest cells, while the posterior part develops from the paraxial mesoderm, which is adjacent to the notochord.<sup>3-7</sup> The morphology of the ST ocur during the early embryonic period and retained throughout life.<sup>8,9</sup> However, dimensions of the ST increase during growth and remain constant around 15 years old.<sup>9</sup> To date, many studies have examined the relationship of the ST shape and dimensions with craniofacial dimensions and conditions in the literature.  $^{1,8,10\mathchar`-22}$  The structural changes in the ST are associated with craniofacial deviations,<sup>11,23</sup> maxillary length,<sup>21</sup> and mandibular prognathism.<sup>22</sup>

ST (especially the sella point) plays a considerable role in orthodontic cephalometric analyses, the determination of the type of skeletal malocclusion, the evaluation of growth changes, and orthodontic treatment results.<sup>17,21,24,25</sup> It has been suggested that the morphology of ST is also related to skeletal malocclusion, craniofacial dimensions, and various congenital and dental anomalies.<sup>1,8,10-18,21,22,24,26-34</sup> This relationship appears to arise from the joint embryological origin of the anterior part of the ST, pituitary gland, and dental epithelial progenitor cells, specifically neural crest cells.<sup>35,36</sup> ST is the main region for migrating these neural crest cells to the maxillary, palatal, and frontonasal developmental zones.<sup>37</sup> Thus, it is of considerable importance to examine the relationship between ST and dental anomalies, especially in the midfacial region. In studies investigating the relationship of ST with various dental anomalies (microdontia, transposition, impaction, hypodontia, hyperdontia), salient differences were observed in morphology and dimensions of ST, and it was stated that there was a clear relationship between these two.<sup>31-34</sup>

Impacted teeth remain completely or partially embedded in the bone or mucosa for over two years beyond the physiological eruption time.<sup>26,38,39</sup> Although there are individual variations in impacted teeth, third molars are the most common, followed by maxillary canines.<sup>40</sup> In the literature, the relationship of impacted maxillary canines (IMC), especially with the morphology and dimensions of ST, attracts attention.<sup>15,17,18,41-44</sup> It is noteworthy to investigate the relationship of the morphological shapes and linear dimensions of ST to these teeth based on possible common embryological or genetic origins of ST and IMC, such as the HOX gene and neural crest cells.

In this research, we aimed to compare the morphological shapes and linear dimensions of the ST among the control group and individuals with IMC with cone-beam computed tomography (CBCT).

#### **Materials and Methods**

#### Study Design

This present study was planned to use CBCT scans from the radiological archives of the Faculty of Dentistry, Atatürk University, retrospectively. After design and planning, the research was approved by the Atatürk University Faculty of Dentistry Ethics Committee (decision number: 2018/1/4), and conducted in eligibility with the Helsinki Declaration as revised in 2013.

## **Subjects**

We included individuals aged 15 years and above in our study. We used CBCT scans of 120 individuals (95 females, 25 males, mean age=31.75) with IMC. The study group was divided into three subgroups: group I (n=40), individuals with right IMC; group II (n=44), individuals with left IMC; and group III (n=36), individuals with bilateral IMC. As a control group, we also included 40 individuals (26 females, 14 males, mean age=26.78) without IMC from the same archive, retrospectively.

## **CBCT Analysis**

All measurements and analyses in this study and control groups were performed with NNT Viewer software (QR-NNT, Quantitative Radiology, Verona, Italy) on CBCT (NewTom FP QR-DVT 9000, Verona, Italy; 110 kVp, 15 mA, 36 s scan time, 21x19 cm field of view-FOV) views in the midsagittal plane (Figure 1a). All evaluations were performed by a dentomaxillofacial radiologist with at least four years of CBCT experience. In case of a conflict in decision making, consensus was reached after discussions with an expert with 10 years of experience at CBCT. All of the CBCT views in this study were re-assessed one mont after the initial assessments by the same observer under the same conditions.

The localization of IMC was classified according to Archer's<sup>45</sup> in our study. Linear dimensions, including the length, depth, and diameter of the ST, were calculated with the methods used by Silverman<sup>46</sup> and Kisling.<sup>47</sup> The length of the ST was calculated as the distance from the tuberculum sellae to the hill of the dorsum sellae (two-pointed arrow in Figure 1b). The depth of the ST was calculated as the perpendicular distance from the arrow joining the tuberculum sellae and the hill of the dorsum sellae to the deepest point on the floor of the fossa (the straight-line in Figure 1b). Finally, the diameter of the ST was measured as the distance among the tuberculum sellae to the farthest point on the posterior inner wall of the fossa (dashed-line in Figure 1b).

The morphology was analyzed according to the classification of basic shapes (oval, round, and flat) by Camp<sup>48</sup> and the classification into six types (type I, normal morphology of ST; type II, oblique anterior wall; type III, ST bridging; type IV, the double contour of the floor; type V, irregularity in the posterior part of the dorsum sellae; and type VI, pyramidal shape of the dorsum sellae) by Axelsson *et al.*<sup>24</sup>

## **Statistical Analysis**

The SPSS ver. 20 (IBM, SPSS Inc., Chicago, IL, USA) was used for all statistical analyses. The agreement between the intra-observer measurements was evaluated using weighted kappa statistics. An independent sample t-test was used to compare the ST dimensions among the study and the control groups. The associations among the morphological shapes of ST were analyzed with the chisquare test. When the p-value was below 0.05, the relationship among the control and study groups was considered statistically significant.

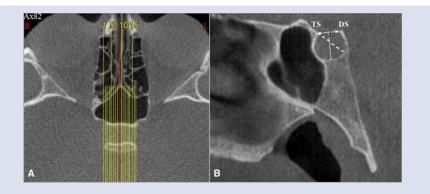

Figure 1. The red line viewed the midsagittal plane selected as a reference CBCT scan for measurements and analysis (a). Reference lines used for measuring the ST sizes on the midsagittal plane (two-pointed arrow, the length of ST; straight-line, the depth of ST; dashed-line, the diameter of ST) (b). TS: Tuberculum Sellae, DS: Dorsum Sellae.

## Results

The kappa value for the intra-observer reliability was 0.81. This value indicates good agreement and reliability between the intra-observer measurements. IMC was located in the palatal in 94 (60.25%) of 156 impacted teeth, the vestibule in 19 (12.20%), in both buccal and palatal bone in 21 (13.45%), centrally between the lateral and first premolar teeth in the alveolar process in 17 (10.90%), the edentulous jaw in five (3.20%) (Table 1).

The length, depth, and diameter of the ST in the control group were significantly different from those in group I (p=0.050, p=0.001, and p=0.018, respectively) (Table 2), group II (p=0.040, p=0.048, and p=0.006, respectively) (Table 3), group III (p=0.014, p=0.039, and p=0.007, respectively) (Table 4). The length of the ST in the control group (10.46 $\pm$ 1.66 mm) was greater than that in groups I (9.76 $\pm$ 1.48 mm), II (9.77 $\pm$ 1.37 mm), and III (9.54 $\pm$ 1.54 mm) (Tables 2-4). The depth of the ST in the control group (8.76 $\pm$ 1.09 mm) was greater than that in groups I (7.86 $\pm$ 1.00 mm), II (8.24 $\pm$ 1.26 mm), and III

 $(8.18\pm1.34 \text{ mm})$  (Tables 2-4). The diameter of the ST in the control group (13.28±1.71 mm) was greater than that in groups I (12.46±1.29 mm), II (12.35±1.30 mm), and III (12.28±1.40 mm) (Tables 2-4).

According to the classification of basic shapes, a flat ST was the most common type in groups I and II and the control group, whereas a round ST was the most common type in group III. Oval ST was the least common type in all groups (Table 5). There were no significant differences in ST shape among the control and study groups (p > 0.05).

According to the second classification (Axelsson *et al.*<sup>24</sup>), type I was the most common, with a frequency of 47.5% (n=19) in the control group, 57.5% (n=23) in group I, 50% (n=22) in group II, and 47.2% (n=17) in group III. The second most common type of ST was type V in the control and study groups. Type IV ST was detected in only two individuals in the control group and no individual in the study group (Table 6). There were no significant associations among ST types in the control and study groups (p>0.05).

Table 1.	The localization of	f IMC accordina	to Archer's.45

		n	%
Palatal		94	60.25
Vestibule		19	12.20
Both buccal and	l palatal bone	21	13.45
Between the lat	eral and first premolar	17	10.90
The edentulous	jaw	5	3.20
Total		156	100
Both buccal and Between the lat The edentulous	eral and first premolar	21 17 5	13.45 10.90 3.20

Table 2. Comparison of	of the ST dimensions	(mm) amona the study a	roup I and the control group.

	C	Control Group		tudy Group I		D*	
	n	mean±sd	n	mean±sd	· ·	P.	
Length	40	10.46±1.66	40	9.76±1.48	1.990	0.050**	
Depth	40	8.76±1.09	40	7.86±1.00	3.856	0.001***	
Diameter	40	13.28±1.71	40	12.46±1.29	2.415	0.018****	
<pre>* Independent sample **p = 0.05</pre>	t-test						

\*\*\*p = 0.01

\*\*\*\*p < 0.05

# Table 3. Comparison of the ST dimensions (mm) among the study group II and the control group.

Control Group		St	udy Group II	+	D*	
n	mean±sd	n	mean±sd	L.	r	
40	10.46±1.66	44	9.77±1.37	2.085	0.040**	
40	8.76±1.09	44	8.24±1.26	2.008	0.048**	
40	13.28±1.71	44	12.35±1.30	2.779	0.006***	
	<b>n</b> 40 40	n mean±sd   40 10.46±1.66   40 8.76±1.09	<b>n mean±sd n</b> 40 10.46±1.66 44 40 8.76±1.09 44	n mean±sd n mean±sd   40 10.46±1.66 44 9.77±1.37   40 8.76±1.09 44 8.24±1.26	n mean±sd n mean±sd   40 10.46±1.66 44 9.77±1.37 2.085   40 8.76±1.09 44 8.24±1.26 2.008	

\* Independent sample t-test

\*\*p < 0.05

\*\*\*p < 0.01

# Table 4. Comparison of the ST dimensions (mm) among the study group III and the control group.

	Control Group		St	udy Group III		D*	
	n	mean±sd	n	mean±sd	L.	P.	
Length	40	10.46±1.66	36	9.54±1.54	2.517	0.014**	
Depth	40	8.76±1.09	36	8.18±1.34	2.103	0.039**	
Diameter	40	13.28±1.71	36	12.28±1.40	2.767	0.007***	

\* Independent sample t-test

\*\*p < 0.05

\*\*\*\*p < 0.01

*Table 5.* Comparison of the morphological shape of the ST among the control and study groups, according to basic shapes classification of Camp.<sup>48</sup>

	Control Group		Study	Study Group I		Study Group II		Study Group III	
	n	%	n	%	n	%	n	%	
Oval	9	22.5	8	20.0	12	27.3	4	11.1	
Round	15	37.5	14	35.0	15	34.1	18	50.0	
Flat	16	40.0	18	45.0	17	38.6	14	38.9	
X <sup>2</sup>			0.211		0.269		2.	124	
P*			0.900		0.874		0.346		

\* Chi-square test

*Table 6.* Comparison of the morphological shape of the ST among the control and study groups, according to six types of classification of Axelsson et al.<sup>24</sup>

	Control Group		Study (	Study Group I		Study Group II		Study Group III	
	n	%	n	%	n	%	n	%	
1	19	47.5	23	57.5	22	50.0	17	47.2	
П	1	2.5	3	7.5	2	4.5	2	5.6	
111	4	10.0	6	15.0	4	9.1	6	16.7	
IV	2	5.0	0	0.0	0	0.0	0	0.0	
V	11	27.5	6	15.0	13	29.5	7	19.4	
VI	3	7.5	2	5.0	3	6.8	4	11.1	
x2			5.452		2.535		3.676		
P*			0.363		0.	771	0.597		

\* Chi-square test

## Discussion

It has been suggested that structural differences in ST are related to the facial skeletal class, 1,8,16,27 skeletal and dentoalveolar dimensions, <sup>21,22,26,28</sup> systemic diseases, <sup>7</sup> and specific anomalies of the midfacial region, such as craniofacial anomalies,<sup>13,24</sup> cleft lip and palate,<sup>11,12,29</sup> and various dental anomalies.<sup>10,14,15,17,18,30</sup> The ST, within which the pituitary gland is situated, mainly develops from neural crest cells, and dental epithelial progenitor cells differentiate from neural crest-derived mesenchyme stem cells.<sup>35,36</sup> Previous studies have reported the relationship of ST with dental anomalies, such as hypodontia,<sup>14,30</sup> dental transposition,<sup>10</sup> and impacted canines.<sup>15,17,18</sup> IMC are one of the most crucial dental anomalies of the midfacial region. Despite the possible common embryological or genetic origin of the s ST and teeth, such as the HOX gene and neural crest cells, a few studies have explored the relationship between the ST morphology with these teeth.

Of the 120 individuals with IMC in our study group, 25 (20.8%) were males and 95 (79.2%) were females. Thus, IMC were more common among females. Many studies have found that age<sup>14,15</sup> and sex<sup>1,8,11,14-16,24,49</sup> do not affect the linear dimensions (length, depth, or diameter) of the ST. However, some studies have reported that age is significantly associated with the size of the ST.<sup>8,17,27</sup> According to Silverman's studies, the dimensions of the ST become nearly stable around 15 years of age in both genders.<sup>46</sup> Additionally, previous research showed that there was no remarkable change in the morphology of the ST after 12 years old.<sup>50</sup> Given the development of the ST, for the ST not to be affected by age-related size changes, we included individuals aged 15 years and above in the present study.

IMC in the palatal position may occur three to six times more often than vestibule position.<sup>26,38,39</sup> In our study, also, 60.25% of all impacted maxillary teeth were located in the palatal. Based on lateral cephalograms, Ali et al.<sup>15</sup>, Tepedino *et al.*<sup>43</sup> and Vitali *et al.*<sup>42</sup> reported that the length of the ST significantly reduced in patients with impacted palatal canines. Canigur Bavbek et al.44 showed that the diameter of ST was significantly smaller in the bilateral impaction group than in unilateral impaction and control groups. Baidas et al.17 reported significant differences in the three linear dimensions of the ST among individuals with and without impacted canines. On the contrary, in the study of Omastova et al.<sup>41</sup>, the linear dimensions of ST were significantly higher in subjects with IMC than in controls. Uğurlu et al.25, in CBCT images, reported no among-group differences in the ST measurements of individuals with unilateral or bilateral impacted canines and without impacted canines, other than the right sella length. In the present study, based on CBCT scans, we observed significant differences in the linear dimensions length, diameter, and depth- of the ST among the control and study groups. Specifically, the length, depth, and diameter of the ST were greater in the control group than in the study groups. This may support the theory that these structures have the same embryological origin. Advanced imaging techniques, such as CBCT, can generate precise information about the ST. The conventional radiographic techniques, which indicate the two-dimensional structure of the ST, cannot provide detailed information about this structure.<sup>12</sup> El Wak *et al.*<sup>20</sup> found significant differences in findings between CBCT scans and lateral cephalograms of the ST. Therefore, we used CBCT scans from archives in our assessments.

According the classification of basic shapes<sup>48</sup> based on CBCT scans of 177 subjects, Yasa et al.<sup>49</sup> reported that the ST was round in 69.5%, flat in 16.4%, oval in 14% subjects. Furthermore, Axelsson et al.<sup>24</sup> classified the ST shapes into six different types -type I, normal ST; type II, oblique anterior Wall; type III, ST bridging; type IV, double contour of the floor; type V, irregularity in the posterior part of the dorsum sellae, and type VI, pyramidal shape of the dorsum sellae-. In addition, Alkofide<sup>19</sup> examined the shape of the ST in lateral cephalometric radiographs of 180 patients according to the classification of Axelsson et al.<sup>24</sup> and revealed that the ST was abnormally shaped in majority of patients with unilateral or bilateral cleft lip/palate compared with that in the individual without this anomaly. Yasa et al.<sup>11</sup> found that the shape of the ST significantly differed between patients with and without cleft lip/palate. Valizadeh et al.1 showed a significant association between the facial skeletal class and ST shape, for example, the ST bridging was frequent in class III patients. Omastova et al.41 and Vitali et al.42 reported a higher prevalence of ST bridging in subjects with IMC, and the impaction status was positively associated with the presence and severity of ST bridging. Baidas et al.<sup>17</sup>, found the ST morphology was normal in 56.4% of individuals with palatally impacted canines, and no significant associations between impaction with the ST shape. In the study by Canigur Bavbek et al.44, normal ST was the most common morphological type in all groups (with and without IMC). It was followed by irregularity (notching) in the posterior part of the dorsum sella. On the other hand, Tepedino et al.43 reported differences in sella morphology between patients with IMC and controls. In our study, according to the classification of basic shapes, a flat ST was the most common type in groups I and II and the control group, whereas a round ST was the most common type in group III. Also, concerning the second classification (Axelsson et al.<sup>24</sup>), normal ST (type I) was seen as the most common in the control and study groups. The second most common type of ST also was "irregularity in the posterior part of the dorsum sellae" (type V) in all groups. There were no significant associations among ST shapes in the control and study groups, although the prevalence of various shapes according to the two classifications used differed among the groups. Although few studies have investigated the connection between ST and IMC in the literature, the findings obtained in our study are consistent with the result of Baidas et al.17 and Canigur Bavbek *et al.*<sup>44</sup>

Although this study fulfilled its aims, this study has some limitations. First, the study population could have been designed to be relatively larger. Second, no evaluation was made regarding ST volume, in addition to linear dimensions. Finally, IMCs were classified according to location, but their relationship with ST was not examined. Further studies should be conducted with a larger sample size and other parameters (e.g., volume and the localization of IMC) should be added.

# Conclusions

The linear dimensions of the ST differed between individuals with and without IMC in our study. The length, depth, and diameter of the ST were greater in the control group than in the study groups. Therefore, it can be suggested that there is a significant association between IMC and ST sizes. Additionally, no significant difference was found among the control and study groups in the morphology of ST according to both classifications. Also, compared to conventional radiography, CBCT can provide more accurate data about the anatomical structure and linear dimensions of the ST. Although there are many studies conducted cadaver, 2D, and 3D imaging techniques about ST, there are few studies on the relationship between ST and IMC. The present research can be a reference for further studies on the common embryological origin of ST and maxillary canines.

### Acknowledgements

This research did not receive any specific grant from funding agencies in the public, commercial, or not-forprofit sectors.

#### **Conflicts of Interest Statement**

The authors declare that they have no conflict of interest.

#### References

**1.** Valizadeh S, Shahbeig S, Mohseni S, Azimi F, Bakhshandeh H. Correlation of Shape and Size of Sella Turcica with the Type of Facial Skeletal Class in an Iranian Group. Iran J Radiol 2015;12(3):e16059. doi:10.5812/iranjradiol.12(3)2015.16059.

**2.** Mutluer S. Sella turcica. Childs Nerv Syst 2006;22(4):333. doi:10.1007/s00381-006-1278-x.

**3.** Kjaer I, Fischer-Hansen B. The adenohypophysis and the cranial base in early human development. J Craniofac Genet Dev Biol 1995;15(3):157-161.

**4.** Kjaer KW, Hansen BF, Keeling JW, Nolting D, Kjaer I.Malformations of cranial base structures and pituitary gland in prenatal Meckel syndrome. APMIS 1999;107(10):937-44.

**5.** Lieberman DE, Ross CF, Ravosa MJ.The primate cranial base: ontogeny, function, and integration. Am J Phys Anthropol 2000;Suppl 31:117-169.

**6.** Kjaer I.Sella turcica morphology and the pituitary gland-a new contribution to craniofacial diagnostics based on histology and neuroradiology. Eur J Orthod 2015;37(1):28-36. doi:10.1093/ejo/cjs091.

**7.** Canigur Bavbek N, Dincer M.Dimensions and morphologic variations of sella turcica in type 1 diabetic patients. Am J Orthod Dentofacial Orthop 2014;145(2):179-87.

doi:10.1016/j.ajodo.2013.10.011.

**8.** Alkofide EA. The shape and size of the sella turcica in skeletal Class I, Class II, and Class III Saudi subjects. Eur J Orthod 2007;29(5):457-463. doi:10.1093/ejo/cjm049.

**9.** Latham RA. The sella point and postnatal growth of the human cranial base. Am J Orthod 1972;61(2):156-162. doi:10.1016/0002-9416(72)90093-0.

**10.** Leonardi R, Farella M, Cobourne MT. An association between sella turcica bridging and dental transposition. Eur J Orthod 2011;33(4):461-465.

**11.** Yasa Y, Bayrakdar IS, Ocak A, Duman SB, Dedeoglu N. Evaluation of sella turcica shape and dimensions in cleft subjects using cone-beam computed tomography. Med Princ Pract 2017;26(3):280-285.

**12.** Sundareswaran S, Nipun CA. Bridging the Gap: Sella Turcica in Unilateral Cleft Lip and Palate Patients. Cleft Palate Craniofac J 2015;52(5):597-604. doi:10.1597/13-258.

**13.** Becktor JP, Einersen S, Kjær I. A sella turcica bridge in subjects with severe craniofacial deviations. Eur J Orthod 2000;22(1):69-74.

**14.** Leonardi R, Barbato E, Vichi M, Caltabiano M. A sella turcica bridge in subjects with dental anomalies. Eur J Orthod 2006;28(6):580-5. doi:10.1093/ejo/cjl032.

**15.** Ali B, Shaikh A, Fida M. Association between sella turcica bridging and palatal canine impaction. Am J Orthod Dentofacial Orthop 2014;146(4):437-441.

**16.** Shah AM, Bashir U, Ilyas T. The shape and size of the sella turcica in skeletal class I, II & III in patients presenting at Islamic International Dental Hospital, Islamabad. Pakistan Oral & Dental Journal 2011;31(1):104-110.

**17.** Baidas LF, Al-Kawari HM, Al-Obaidan Z, Al-Marhoon A, Al-Shahrani S. Association of sella turcica bridging with palatal canine impaction in skeletal Class I and Class II. Clin Cosmet Investig Dent 2018;10:179-187. doi:10.2147/CCIDE.S161164.

**18.** Ortiz PM, Tabbaa S, Flores-Mir C, Al-Jewair T. A CBCT Investigation of the Association between Sella-Turcica Bridging and Maxillary Palatal Canine Impaction. Biomed Res Int 2018;2018:4329050. doi:10.1155/2018/4329050.

**19.** Alkofide EA. Sella turcica morphology and dimensions in cleft subjects. Cleft Palate Craniofac J 2008;45(6):647-653. doi:10.1597/07-058.1.

**20.** El Wak T, Akl R, Mati M, Khoury E, Ghoubril J. Association between sella turcica bridging and palatal canine impaction: Evaluation using lateral cephalograms and CBCT. Int Orthod 2018;16(2):338-348. doi:10.1016/j.ortho.2018.03.003.

**21.** Neha, Mogra S, Shetty VS, Shetty S. Sella size and jaw bases-Is there a correlation??? Contemp Clin Dent 2016;7(1):61-66. doi:10.4103/0976-237X.177105.

**22.** Cutovic T, Pavlovic J, Kozomara R. [Analysis of dimensions of sella turcica in patients with mandibular prognathism]. Vojnosanit Pregl 2008;65(6):456-461. doi:10.2298/vsp0806456c.

**23.** Kjaer I, Keeling JW, Reintoft I, Nolting D, Fischer Hansen B. Pituitary gland and sella turcica in human trisomy 21 fetuses related to axial skeletal development. Am J Med Genet 1998;80(5):494-500.

**24.** Axelsson S, Storhaug K, Kjaer I. Post-natal size and morphology of the sella turcica. Longitudinal cephalometric standards for Norwegians between 6 and 21 years of age. Eur J Orthod 2004;26(6):597-604. doi:10.1093/ejo/26.6.597.

**25.** Ugurlu M, Bayrakdar IS, Kahraman F, Oksayan R, Dagsuyu IM. Evaluation of the relationship between impacted canines and three-dimensional sella morphology. Surg Radiol Anat 2020;42(1):23-29. doi: 10.1007/s00276-019-02328-2.

**26.** MF DO-A, Arriola-Guillen LE, Rodriguez-Cardenas YA, Ruiz-Mora GA. Skeletal and dentoalveolar bilateral dimensions in unilateral palatally impacted canine using cone beam computed tomography. Prog Orthod 2017;18(1):7. doi:10.1186/s40510-017-0160-6.

**27.** Preston CB. Pituitary fossa size and facial type. Am J Orthod 1979;75(3):259-63. doi:10.1016/0002-9416(79) 90273-2.

**28.** Bjork A, Skieller V. Normal and abnormal growth of the mandible. A synthesis of longitudinal cephalometric implant studies over a period of 25 years. Eur J Orthod 1983;5(1):1-46. doi:10.1093/ejo/5.1.1.

**29.** Ju KS, Bae HG, Park HK, Chang JC, Choi SK, Sim KB. Morphometric study of the korean adult pituitary glands and the diaphragma sellae. J Korean Neurosurg Soc 2010;47(1):42-47. doi:10.3340/jkns.2010.47.1.42.

**30.** Pirinen S, Arte S, Apajalahti S. Palatal displacement of canine is genetic and related to congenital absence of teeth. J Dent Res 1996;75(10):1742-1746.

**31.** Kaya Y, Öztaş E, Goymen M, Keskin S. Sella turcica bridging and ponticulus posticus calcification in subjects with different dental anomalies. Am J Orthod Dentofacial Orthop 2021;159(5):627-634.

**32.** Alqahtani H. Association between sella turcica bridging and congenitally missing maxillary lateral incisors. J Dent Sci 2020;15(1):59-64.

**33.** Guarnieri R, Germanò F, Altieri F, Cassetta M, Grenga C, Padalino G, et al. Predictive Analysis of Maxillary Canine Impaction through Sella Turcica Bridging, Ponticulus Posticus Calcification, and Lateral Incisor Anomalies: A Retrospective Observational Study. Methods Protoc 2022;5(6):91.

**34.** Mortezai O, Rahimi H, Tofangchiha M, Radfar S, Ranjbaran M, Pagnoni F, et al. Relationship of the Morphology and Size of Sella Turcica with Dental Anomalies and Skeletal Malocclusions. Diagnostics (Basel) 2023;13(19):3088.

**35.** Miletich I, Sharpe PT. Neural crest contribution to mammalian tooth formation. Birth Defects Res C Embryo Today 2004;72(2):200-12. doi:10.1002/bdrc.20012.

**36.** Morotomi T, Kawano S, Toyono T, Kitamura C, Terashita M, Uchida T et al. In vitro differentiation of dental epithelial progenitor cells through epithelial–mesenchymal interactions. Arch Oral Biol 2005;50(8):695-705.

**37.** Sharpe PT. Neural crest and tooth morphogenesis. Adv Dent Res 2001;15(1):4-7.

**38.** Grover PS, Lorton L. The incidence of unerupted permanent teeth and related clinical cases. Oral Surg Oral Med Oral Pathol 1985;59(4):420-425.

**39.** Al-Zoubi H, Alharbi AA, Ferguson DJ, Zafar MS. Frequency of impacted teeth and categorization of impacted canines: A retrospective radiographic study using orthopantomograms. Eur J Dent 2017;11(1):117-21. doi:10.4103/ejd.ejd-308-316.

**40.** Pedro FL, Bandeca MC, Volpato LE, Marques AT, Borba AM, Musis CR et al. Prevalence of impacted teeth in a Brazilian subpopulation. J Contemp Dent Pract 2014;15(2):209-13. doi:10.5005/jp-journals-10024-1516.

**41.** Omastova A, Valikova P, Cernochova P, Dusek L, Izakovicova Holla L. Morphological types of sella turcica bridging and sella turcica dimensions in relation to palatal canine impaction: a retrospective study. J Clin Pediatr Dent 2023;47(5):124-132.

**42.** Vitali FC, Cardoso IV, Cardoso M, Duque TM, Vieira GL. Association between sella turcica bridging and impacted maxillary canines. Gen Dent 2022;70(4):54-58.

**43.** Tepedino M, Laurenziello M, Guida L, Montaruli G, Grassia V, Chimenti C, Campanelli M, Ciavarella D. Sella turcica and craniofacial morphology in patients with palatally displaced canines: a retrospective study. Folia Morphol (Warsz) 2020;79(1):51-57.

**44.** Canigur Bavbek N, Akay G, Kar İ, Tuncer C, Güngör K, Baloş Tuncer B. Relationship between palatally impacted canines and dimensions and morphology of sella turcica: A cone-beam computed tomography study. Am J Orthod Dentofacial Orthop 2022;162(5):626-635.

**45.** Archer WH. Oral and Maxillofacial Surgery. Philadelphia, USA: WB Saunders Company:1975.

**46.** Silverman FN. Roentgen standards fo-size of the pituitary fossa from infancy through adolescence. Am J Roentgenol Radium Ther Nucl Med 1957;78(3):451-460.

**47.** Kisling E. A comparative roentgen cephalometric study in adult males. Copenhagen, Munksgaard; 1996.

**48.** Camp JD. The normal and pathological anatomy of the sella turcica as revealed by roentgenograms. Am J Roentgenol 1924;12:143-155.

**49.** Yasa Y, Ocak A, Bayrakdar IS, Duman SB, Gumussoy I. Morphometric analysis of sella turcica using cone beam computed tomography. J Craniofac Surg 2017;28(1):e70-74.

**50.** Björk A. Cranial base development: a follow-up x-ray study of the individual variation in growth occurring between the ages of 12 and 20 years and its relation to brain case and face development. Am J Orthod 1955;41(3):198-225.